Table of Contents

Acknowledgments	xiii
Foreword	xiv
Preface	xv
Preface to the First Edition	xvii



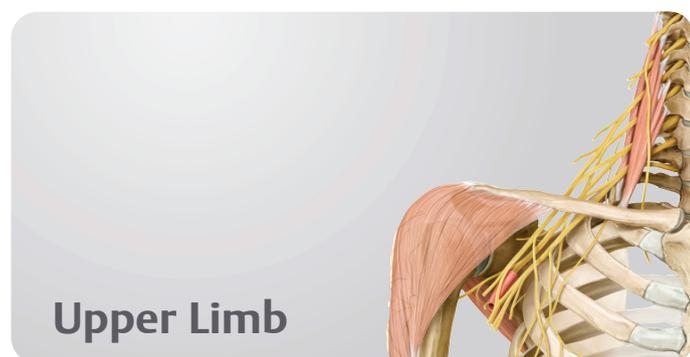

1 Surface Anatomy

Surface Anatomy

2 Shoulder & Arm

Bones of the Upper Limb

Clavicle & Scapula

Humerus

Joints of the Shoulder

Joints of the Shoulder: Glenohumeral Joint

Subacromial Space & Bursae

Anterior Muscles of the Shoulder & Arm (I)

Anterior Muscles of the Shoulder & Arm (II)

Posterior Muscles of the Shoulder & Arm (I)

Posterior Muscles of the Shoulder & Arm (II)

Muscle Facts (I)

Muscle Facts (II)

Muscle Facts (III)

Muscle Facts (IV)

3 Elbow & Forearm

Radius & Ulna

Elbow Joint

Ligaments of the Elbow Joint

Radioulnar Joints

Muscles of the Forearm: Anterior Compartment

Muscles of the Forearm: Posterior Compartment

Muscle Facts (I)

Muscle Facts (II)

Muscle Facts (III)

4 Wrist & Hand

Bones of the Wrist & Hand

Carpal Bones

Joints of the Wrist & Hand

Ligaments of the Hand

Ligaments & Compartments of the Wrist

Ligaments of the Fingers

Muscles of the Hand: Superficial & Middle Layers

Muscles of the Hand: Middle & Deep Layers

Dorsum of the Hand

Muscle Facts (I)

Muscle Facts (II)

5 Neurovasculature

Arteries of the Upper Limb

Veins & Lymphatics of the Upper Limb

Nerves of the Upper Limb: Brachial Plexus

Supraclavicular Branches & Posterior Cord

Posterior Cord: Axillary & Radial Nerves

Medial & Lateral Cords

Median & Ulnar Nerves

Superficial Veins & Nerves of the Upper Limb

Posterior Shoulder & Arm

Anterior Shoulder

Axilla

Anterior Arm & Cubital Region

Anterior & Posterior Forearm

Carpal Region

Palm of the Hand

Dorsum of the Hand

6 Sectional & Radiographic Anatomy

Sectional Anatomy of the Upper Limb

Radiographic Anatomy of the Upper Limb (I)

Radiographic Anatomy of the Upper Limb (II)

Radiographic Anatomy of the Upper Limb (III)

Radiographic Anatomy of the Upper Limb (IV)



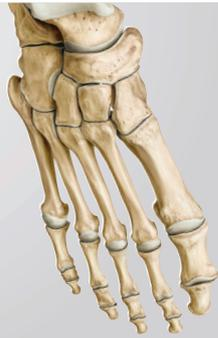

Lower Limb

7 Surface Anatomy

Surface Anatomy

8 Hip & Thigh

Bones of the Lower Limb

Femur

Hip Joint: Overview

Hip Joint: Ligaments & Capsule

Anterior Muscles of the Hip, Thigh & Gluteal Region (I)

Anterior Muscles of the Hip, Thigh & Gluteal Region (II)

Posterior Muscles of the Hip, Thigh & Gluteal Region (I)

Posterior Muscles of the Hip, Thigh & Gluteal Region (II)

Muscle Facts (I)

Muscle Facts (II)

Muscle Facts (III)

9 Knee & Leg

Tibia & Fibula

Knee Joint: Overview

Knee Joint: Capsule, Ligaments & Bursae

Knee Joint: Ligaments & Menisci

Cruciate Ligaments

Knee Joint Cavity

Muscles of the Leg: Anterior & Lateral Compartments

Muscles of the Leg: Posterior Compartment

Muscle Facts (I)

Muscle Facts (II)

10 Ankle & Foot

Bones of the Foot

Joints of the Foot (I)

Joints of the Foot (II)

Joints of the Foot (III)

Ligaments of the Ankle & Foot

Plantar Vault & Arches of the Foot

Muscles of the Sole of the Foot

Muscles & Tendon Sheaths of the Foot

Muscle Facts (I)

Muscle Facts (II)

11 Neurovasculature

Arteries of the Lower Limb

Veins & Lymphatics of the Lower Limb

Lumbosacral Plexus

Nerves of the Lumbar Plexus

Nerves of the Lumbar Plexus: Obturator & Femoral Nerves

Nerves of the Sacral Plexus

Nerves of the Sacral Plexus: Sciatic Nerve

Superficial Nerves & Veins of the Lower Limb

Topography of the Inguinal Region

Topography of the Gluteal Region

Topography of the Anterior, Medial & Posterior Thigh

Topography of the Posterior Compartment

of the Leg & Foot

Topography of the Lateral & Anterior Compartments

of the Leg & Dorsum of the Foot

Topography of the Sole of the Foot

12 Sectional & Radiographic Anatomy

Sectional Anatomy of the Lower Limb

Radiographic Anatomy of the Lower Limb (I)

Radiographic Anatomy of the Lower Limb (II)

Radiographic Anatomy of the Lower Limb (III)

Radiographic Anatomy of the Lower Limb (IV)



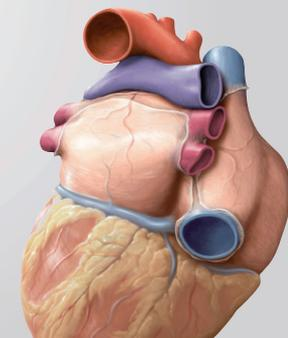

Thorax

13 Surface Anatomy

Surface Anatomy

14 Thoracic Wall

Thoracic Skeleton

Sternum & Ribs

Joints of the Thoracic Cage
 Thoracic Wall Muscle Facts
 Diaphragm
 Neurovasculature of the Diaphragm
 Arteries & Veins of the Thoracic Wall
 Nerves of the Thoracic Wall
 Neurovascular Topography of the Thoracic Wall
 Female Breast
 Lymphatics of the Female Breast

15 Thoracic Cavity

Divisions of the Thoracic Cavity
 Arteries of the Thoracic Cavity
 Veins of the Thoracic Cavity
 Lymphatics of the Thoracic Cavity
 Nerves of the Thoracic Cavity

16 Mediastinum

Mediastinum: Overview
 Mediastinum: Structures
 Heart: Functions & Relations
 Pericardium
 Heart: Surfaces & Chambers
 Heart: Valves
 Arteries & Veins of the Heart
 Conduction & Innervation of the Heart
 Pre- & Postnatal Circulation
 Esophagus
 Neurovasculature of the Esophagus
 Lymphatics of the Mediastinum

17 Pulmonary Cavities

Pulmonary Cavities
 Pleura: Subdivisions, Recesses & Innervation
 Lungs
 Bronchopulmonary Segments of the Lungs
 Trachea & Bronchial Tree
 Respiratory Mechanics
 Pulmonary Arteries & Veins
 Neurovasculature of the Tracheobronchial Tree
 Lymphatics of the Pleural Cavity

18 Sectional & Radiographic Anatomy

Sectional Anatomy of the Thorax
 Radiographic Anatomy of the Thorax (I)
 Radiographic Anatomy of the Thorax (II)
 Radiographic Anatomy of the Thorax (III)



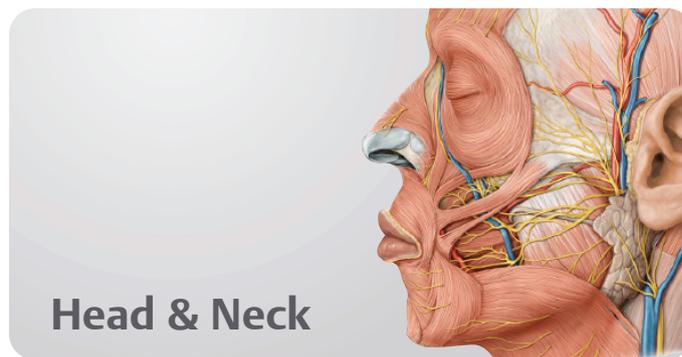

19 Surface Anatomy

Surface Anatomy

20 Bones of the Head

Anterior & Lateral Skull
 Posterior Skull & Calvaria
 Base of the Skull
 Neurovascular Pathways Exiting or Entering
 the Cranial Cavity
 Ethmoid & Sphenoid Bones

21 Muscles of the Skull & Face

Muscles of Facial Expression & of Mastication
 Muscle Origins & Insertions on the Skull
 Muscle Facts (I)
 Muscle Facts (II)

22 Cranial Nerves

Cranial Nerves: Overview
 CN I & II: Olfactory & Optic Nerves
 CN III, IV & VI: Oculomotor, Trochlear & Abducent Nerves
 CN V: Trigeminal Nerve
 CN VII: Facial Nerve
 CN VIII: Vestibulocochlear Nerve
 CN IX: Glossopharyngeal Nerve
 CN X: Vagus Nerve
 CN XI & XII: Accessory & Hypoglossal Nerves
 Autonomic Innervation

23 Neurovasculature of the Skull & Face

Innervation of the Face
 Arteries of the Head & Neck
 External Carotid Artery: Anterior, Medial &
 Posterior Branches
 External Carotid Artery: Terminal Branches
 Veins of the Head & Neck

Meninges
 Dural Sinuses
 Topography of the Superficial Face
 Topography of the Parotid Region & Temporal Fossa
 Topography of the Infratemporal Fossa
 Neurovasculature of the Infratemporal Fossa

24 Oral Cavity & Pharynx

Bones of the Oral Cavity
 Temporomandibular Joint
 Teeth
 Oral Cavity Muscle Facts
 Innervation of the Oral Cavity
 Tongue
 Topography of the Oral Cavity & Salivary Glands
 Tonsils & Pharynx
 Pharyngeal Muscles
 Neurovasculature of the Pharynx

25 Orbit & Eye

Bones of the Orbit
 Muscles of the Orbit
 Neurovasculature of the Orbit
 Topography of the Orbit
 Orbit & Eyelid
 Eyeball
 Cornea, Iris & Lens

26 Nasal Cavity & Nose

Bones of the Nasal Cavity
 Paranasal Air Sinuses
 Neurovasculature of the Nasal Cavity
 Pterygopalatine Fossa

27 Temporal Bone & Ear

Temporal Bone
 External Ear & Auditory Canal
 Middle Ear: Tympanic Cavity
 Middle Ear: Ossicular Chain & Tympanic Membrane
 Arteries of the Middle Ear
 Inner Ear

28 Neck

Muscle Facts (I)
 Muscle Facts (II)
 Muscle Facts (III)
 Arteries & Veins of the Neck
 Lymphatics of the Neck

Innervation of the Neck
 Larynx: Cartilage & Structure
 Larynx: Muscles & Levels
 Neurovasculature of the Larynx, Thyroid & Parathyroids
 Topography of the Neck: Regions & Fascia
 Topography of the Anterior Cervical Region
 Topography of the Anterior & Lateral Cervical Regions
 Topography of the Lateral Cervical Region
 Topography of the Posterior Cervical Region

29 Sectional & Radiographic Anatomy

Sectional Anatomy of the Head & Neck (I)
 Sectional Anatomy of the Head & Neck (II)
 Sectional Anatomy of the Head & Neck (III)
 Sectional Anatomy of the Head & Neck (IV)
 Sectional Anatomy of the Head & Neck (V)
 Radiographic Anatomy of the Head & Neck (I)
 Radiographic Anatomy of the Head & Neck (II)
 Radiographic Anatomy of the Head & Neck (III)



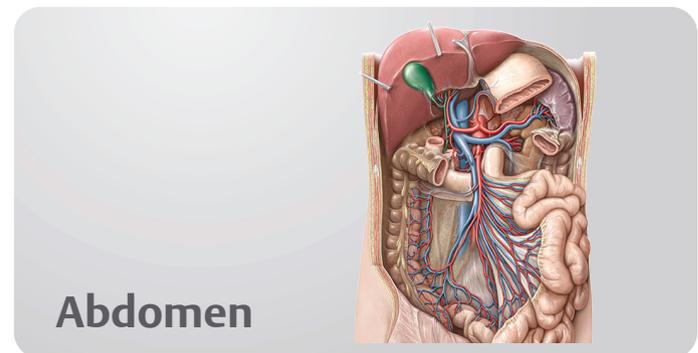

30 Surface Anatomy

Surface Anatomy

31 Abdominal Wall

Bony Framework for the Abdominal Wall
 Muscles of the Anterolateral Abdominal Wall
 Rectus Sheath & Posterior Abdominal Wall
 Abdominal Wall Muscle Facts
 Inguinal Region & Canal
 Inguinal Region & Inguinal Hernias
 Scrotum & Spermatic Cord

32 Abdominal Cavity & Spaces

Divisions of the Abdominopelvic Cavity
 Peritoneum, Mesenteries & Omenta
 Mesenteries & Peritoneal Recesses

Lesser Omentum & Omental Bursa
Mesenteries & Posterior Abdominal Wall

33 Internal Organs

Stomach
Duodenum
Jejunum & Ileum
Cecum, Appendix & Colon
Liver: Overview
Liver: Lobes & Segments
Gallbladder & Bile Ducts
Pancreas & Spleen
Kidneys & Suprarenal Glands (I)
Kidneys & Suprarenal Glands (II)

34 Neurovasculature

Arteries of the Abdominal Wall & Organs
Abdominal Aorta & Renal Arteries
Celiac Trunk
Superior & Inferior Mesenteric Arteries
Veins of the Abdominal Wall & Organs
Inferior Vena Cava & Renal Veins
Portal Vein
Superior & Inferior Mesenteric Veins
Lymphatics of the Abdominal Wall & Organs
Lymph Nodes of the Posterior Abdominal Wall
Lymph Nodes of the Supracolic Organs
Lymph Nodes of the Infracolic Organs
Nerves of the Abdominal Wall
Autonomic Innervation: Overview
Autonomic Innervation & Referred Pain
Innervation of the Foregut & Urinary Organs
Innervation of the Intestines

35 Sectional & Radiographic Anatomy

Sectional Anatomy of the Abdomen
Radiographic Anatomy of the Abdomen (I)
Radiographic Anatomy of the Abdomen (II)

36 Surface Anatomy

Surface Anatomy

37 Bones, Ligaments & Muscles

Pelvic Girdle
Female & Male Pelvis
Female & Male Pelvic Measurements
Pelvic Ligaments
Muscles of the Pelvic Floor & Perineum
Pelvic Floor & Perineal Muscle Facts

38 Spaces

Contents of the Pelvis
Peritoneal Relationships
Pelvis & Perineum

39 Internal Organs

Rectum & Anal Canal
Ureters
Urinary Bladder & Urethra
Overview of the Genital Organs
Uterus & Ovaries
Ligaments & Fascia of the Deep Pelvis
Vagina
Female External Genitalia
Penis, Testis & Epididymis
Male Accessory Sex Glands

40 Neurovasculature

Overview of the Blood Supply to Pelvic Organs & Wall
Arteries & Veins of the Male Pelvis
Arteries & Veins of the Female Pelvis
Arteries & Veins of the Rectum & External Genitalia
Lymphatics of the Pelvis
Lymph Nodes of the Genitalia
Autonomic Innervation of the Genital Organs
Autonomic Innervation of the Urinary Organs
& Rectum
Neurovasculature of the Male & Female Perineum

41 Sectional & Radiographic Anatomy

Sectional Anatomy of the Pelvis & Perineum
Radiographic Anatomy of the Female Pelvis
Radiographic Anatomy of the Male Pelvis

Pelvis & Perineum





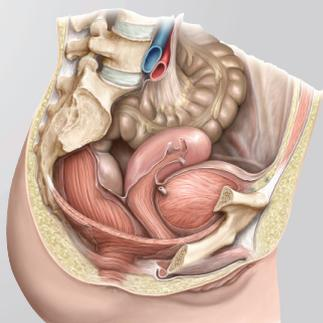

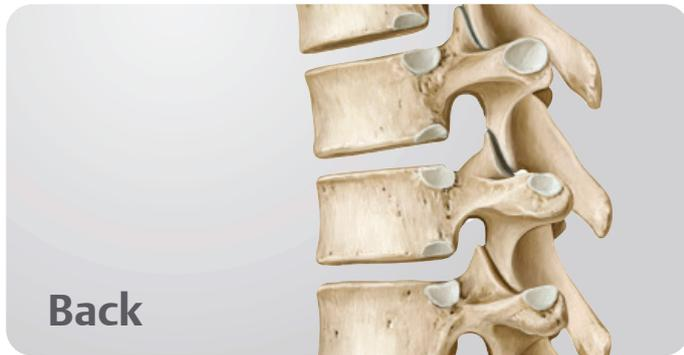

42 Surface Anatomy

Surface Anatomy

43 Bones, Ligaments & Joints

Vertebral Column: Overview

Vertebral Column: Elements

Cervical Vertebrae

Thoracic & Lumbar Vertebrae

Sacrum & Coccyx

Intervertebral Disks

Joints of the Vertebral Column: Overview

Joints of the Vertebral Column: Craniovertebral Region

Vertebral Ligaments: Overview & Cervical Spine

Vertebral Ligaments: Thoracolumbar Spine

44 Muscles

Muscles of the Back: Overview

Intrinsic Muscles of the Cervical Spine

Intrinsic Muscles of the Back

Muscle Facts (I)

Muscle Facts (II)

Muscle Facts (III)

45 Neurovasculature

Arteries & Veins of the Back

Nerves of the Back

Spinal Cord

Spinal Cord Segments & Spinal Nerves

Arteries & Veins of the Spinal Cord

Neurovascular Topography of the Back

46 Sectional & Radiographic Anatomy

Radiographic Anatomy of the Back (I)

Radiographic Anatomy of the Back (II)



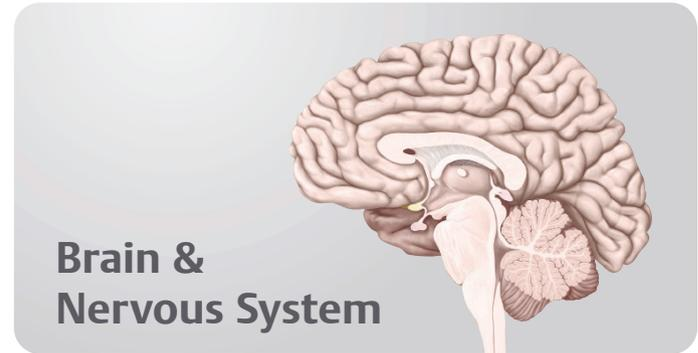

47 Brain

Nervous System: Overview

Nervous System: Development

Brain, Macroscopic Organization

Diencephalon

Brainstem & Cerebellum

Ventricles & CSF Spaces

48 Blood Vessels of the Brain

Veins & Venous Sinuses of the Brain

Arteries of the Brain

49 Functional Systems

Anatomy & Organization of the Spinal Cord

Sensory & Motor Pathways

50 Autonomic Nervous System

Autonomic Nervous System (I): Overview

Autonomic Nervous System (II)

51 Sectional & Radiographic Anatomy

Sectional Anatomy of the Nervous System

Radiographic Anatomy of the Nervous System